



## Bioscientia Medicina: Journal of Biomedicine & Translational Research

Journal Homepage: [www.bioscmed.com](http://www.bioscmed.com)

# Successful Epidural Anesthesia Management in Cesarean Section for a Patient with Eisenmenger Syndrome: A Case Report

Abdi Kumala<sup>1\*</sup>, Novita Anggraeni<sup>2</sup>, Sony<sup>2</sup>

<sup>1</sup>Anesthesiology and Intensive Therapy Specialist Education Program, Faculty of Medicine, Universitas Riau, Pekanbaru, Indonesia

<sup>2</sup>Department of Anesthesiology and Intensive Therapy, Arifin Achmad Regional General Hospital/Faculty of Medicine, Universitas Riau, Pekanbaru, Indonesia

### ARTICLE INFO

#### Keywords:

Cesarean section  
Eisenmenger syndrome  
Epidural anesthesia  
Hemodynamic stability  
Pregnancy

#### \*Corresponding author:

Abdi Kumala

#### E-mail address:

[abdikumala13@gmail.com](mailto:abdikumala13@gmail.com)

All authors have reviewed and approved the final version of the manuscript.

<https://doi.org/10.37275/bsm.v9i2.1197>

### ABSTRACT

**Background:** Eisenmenger syndrome is a rare and complex condition that poses significant challenges for anesthesiologists during pregnancy, particularly during labor and delivery. The physiological changes associated with pregnancy, such as increased cardiac output and blood volume, can exacerbate the hemodynamic instability in these patients. Careful selection of anesthetic techniques and agents is crucial to maintain hemodynamic stability and ensure the safety of both mother and fetus. **Case presentation:** We present the case of a 34-35-week pregnant woman with Eisenmenger syndrome who underwent a successful cesarean section under epidural anesthesia. The patient's hemodynamic parameters were closely monitored throughout the procedure, and no significant complications were encountered. **Conclusion:** This case report demonstrates that epidural anesthesia can be a safe and effective option for cesarean section in patients with Eisenmenger syndrome. Meticulous planning, close monitoring, and prompt management of potential complications are essential for a successful outcome.

### 1. Introduction

Eisenmenger syndrome represents a formidable challenge in the realm of cardiology and anesthesiology, particularly when encountered in the context of pregnancy. This intricate condition, characterized by pulmonary hypertension and the reversal of blood flow through congenital heart defects, necessitates a profound understanding of its pathophysiology and meticulous management to ensure the well-being of both mother and fetus. The delicate interplay between the cardiovascular and respiratory systems in Eisenmenger syndrome patients is further complicated by the physiological

adaptations that accompany pregnancy, underscoring the need for specialized care and expertise. The syndrome's namesake, Victor Eisenmenger, a German physician, first elucidated its features in 1897, shedding light on the complex interplay between congenital heart defects, pulmonary hypertension, and cyanosis. Eisenmenger syndrome typically arises from pre-existing left-to-right shunts, such as atrial septal defects, ventricular septal defects, or patent ductus arteriosus, which, if left uncorrected, can lead to increased pulmonary blood flow and, eventually, pulmonary hypertension. As pulmonary vascular resistance rises, the direction of blood flow reverses,

becoming right-to-left, bypassing the lungs and resulting in systemic arterial oxygen desaturation, manifesting as cyanosis. The pathophysiology of Eisenmenger syndrome is a complex cascade of events, initiated by the increased pulmonary blood flow and pressure. This overload strains the pulmonary vasculature, leading to vascular remodeling and vasoconstriction, further exacerbating pulmonary hypertension. The right ventricle, confronted with elevated pulmonary resistance, undergoes hypertrophy and dilatation in an attempt to maintain adequate cardiac output. However, this compensatory mechanism is often unsustainable, eventually leading to right heart failure.<sup>1-4</sup>

The clinical presentation of Eisenmenger syndrome is diverse, ranging from asymptomatic to severe life-threatening complications. Dyspnea, fatigue, and cyanosis are common manifestations, reflecting impaired oxygenation and cardiac function. Syncope, chest pain, and hemoptysis may also occur as the disease progresses. Complications such as heart failure, arrhythmias, thromboembolism, and endocarditis pose significant risks to patients with Eisenmenger syndrome. The management of Eisenmenger syndrome is multifaceted, focusing on alleviating symptoms, preventing complications, and optimizing quality of life. Medical therapies, including vasodilators, diuretics, and anticoagulants, play a crucial role in managing pulmonary hypertension and mitigating thromboembolic events. In some cases, heart-lung transplantation may be considered as a life-saving intervention.<sup>5-7</sup>

Pregnancy in women with Eisenmenger syndrome presents unique challenges due to the profound physiological changes that occur during gestation. The increase in blood volume and cardiac output can further strain the already compromised cardiovascular system, increasing the risk of maternal and fetal complications. Maternal mortality rates in Eisenmenger syndrome pregnancies are alarmingly high, underscoring the need for careful planning and management. Anesthetic considerations for Eisenmenger syndrome patients undergoing surgical

procedures, including cesarean section, are of paramount importance. The choice of anesthesia must be individualized, taking into account the patient's hemodynamic status, the urgency of the procedure, and the potential risks and benefits of each technique. General anesthesia, while sometimes necessary, carries the risk of hemodynamic instability and respiratory compromise. Regional anesthesia, such as epidural or spinal anesthesia, may offer a safer alternative, but careful monitoring for hypotension and other complications is essential.<sup>8-10</sup> In this case report, we present the successful management of a 34-35-week pregnant woman with Eisenmenger syndrome who underwent a cesarean section under epidural anesthesia.

## **2. Case Presentation**

This report details the case of a 34-year-old woman, gravida 2, para 1, with a history of Eisenmenger syndrome secondary to an atrial septal defect (ASD). Her medical history reveals a complex interplay of cardiovascular challenges and the physiological adaptations of pregnancy, necessitating a comprehensive and multi-faceted approach to her care. The patient's journey began 15 years prior to her current presentation when she was diagnosed with Eisenmenger syndrome. This diagnosis, confirmed by echocardiography, revealed the presence of an ASD, a congenital heart defect that allows blood to flow between the left and right atria. Over time, this left-to-right shunting led to increased pulmonary blood flow and pressure, culminating in pulmonary hypertension and the reversal of shunt direction, characteristic of Eisenmenger syndrome. This reversal, from left-to-right to right-to-left, results in deoxygenated blood bypassing the lungs and entering the systemic circulation, causing cyanosis, a bluish discoloration of the skin and mucous membranes. One week prior to her admission to our hospital, the patient experienced a notable worsening of her symptoms, primarily characterized by shortness of breath, particularly during physical activity. This exertional dyspnea is a hallmark of Eisenmenger syndrome, reflecting the

body's struggle to maintain adequate oxygenation in the face of compromised pulmonary circulation. The increased oxygen demand imposed by physical activity exacerbates the existing hypoxemia, leading to breathlessness. This symptom, coupled with the patient's known history of Eisenmenger syndrome, raised concerns about a potential exacerbation of her condition, possibly indicating the onset of heart failure. One day prior to her admission, the patient reported experiencing sensations of tightness in her abdomen. While this symptom could be attributed to various factors, in the context of her pregnancy, it raised the possibility of uterine contractions, either true labor contractions or Braxton Hicks contractions, often referred to as "false labor." This development further underscored the complexity of her case, as the potential for labor superimposed on her underlying cardiac condition presented a significant challenge. Upon admission to our hospital, the patient presented with a constellation of symptoms and clinical findings indicative of her underlying Eisenmenger syndrome and potential complications. She continued to experience shortness of breath, accompanied by a phlegmy cough, suggesting possible pulmonary congestion. The tightness in her abdomen persisted, adding to her discomfort and raising concerns about the progression of labor. A thorough physical examination revealed several key findings. Her blood pressure was measured at 127/83 mmHg, within the normal range for a pregnant woman. However, her heart rate was elevated at 97 beats per minute, likely reflecting a compensatory response to her underlying cardiac condition and potential hypoxemia. Her respiratory rate was also elevated at 24-27 breaths per minute, further indicating respiratory distress. Oxygen saturation, a critical measure of blood oxygen levels, was 95% while the patient was receiving supplemental oxygen at a rate of 15 liters per minute via a non-rebreather mask. This indicated that despite supplemental oxygen, her blood oxygen levels were borderline, highlighting the severity of her pulmonary compromise. Physical examination also revealed distended jugular veins, a sign of increased central

venous pressure, often associated with heart failure. Additionally, edema, or swelling, was observed in both lower extremities, further supporting the possibility of heart failure. Despite these concerning findings, the patient did not exhibit pallor, an unhealthy pale appearance, suggesting that her anemia, if present, was not severe. Auscultation of her chest revealed normal vesicular breath sounds, indicating clear airways, and no heart murmurs were detected, suggesting that her underlying ASD was not causing significant turbulent blood flow at that time. An electrocardiogram (ECG) was performed to assess the electrical activity of the patient's heart. The ECG showed sinus rhythm, indicating a normal heart rhythm originating from the sinoatrial node, the heart's natural pacemaker. However, the heart rate was elevated at 125 beats per minute, consistent with the tachycardia observed during physical examination. The ECG also revealed right axis deviation, a pattern suggesting right ventricular hypertrophy, a common finding in Eisenmenger syndrome due to the increased workload placed on the right ventricle. T-wave inversions were noted in leads II, III, aVF, and V1-V6, which can be associated with various cardiac conditions, including right ventricular strain. Importantly, the ECG did not show any signs of left ventricular hypertrophy, indicating that the left ventricle was not significantly affected. A comprehensive panel of laboratory investigations was conducted to assess the patient's overall health and identify any potential abnormalities; Hemoglobin: 13 g/dL (within the normal range for pregnant women); Leukocytes: 6,520/mm<sup>3</sup> (within the normal range); Platelets: 271,000/mm<sup>3</sup> (within the normal range); Hematocrit: 42% (within the normal range for pregnant women); PT: 15 seconds (within the normal range); INR: 1.06 (within the normal range); APTT: 34 seconds (within the normal range); Blood glucose: 162 mg/dL (elevated, possibly gestational diabetes); Albumin: 2.8 g/dL (low, indicating hypoalbuminemia); AST: 35 U/L (within the normal range); ALT: 26 U/L (within the normal range); Urea: 30 mg/dL (within the normal range); Creatinine: 0.80 mg/dL (within the

normal range); D-dimer: 4.39 (elevated, possibly indicating increased clotting activity); Sodium: 133 mmol/L (low, indicating hyponatremia); Potassium: 3.8 mmol/L (within the normal range); Chloride: 98 mmol/L (within the normal range); ABG: within normal limits (indicating adequate gas exchange). These laboratory results provided valuable insights into the patient's condition. The hypoalbuminemia could be attributed to various factors, including decreased protein intake, impaired liver function, or increased protein loss. Hyponatremia, or low sodium levels, could be related to fluid imbalances or hormonal changes associated with pregnancy. The elevated D-dimer level warranted further investigation to rule out any thromboembolic events. A chest X-ray was obtained to visualize the patient's chest and assess her heart and lungs. The X-ray revealed cardiomegaly, an enlargement of the heart, which is a common finding in patients with Eisenmenger syndrome due to the compensatory hypertrophy of the right ventricle. Based on the comprehensive evaluation of the patient's medical history, clinical presentation, physical examination findings, laboratory results, and imaging studies, a diagnosis of Eisenmenger syndrome secondary to ASD was confirmed. The patient's condition was further complicated by; Heart failure (New York Heart Association functional class III); This classification indicates that the patient experiences marked limitation of physical activity, with comfortable at rest but less than ordinary activity causing fatigue, palpitation, or dyspnea; Pulmonary hypertension: Elevated pressure in the pulmonary arteries, a key feature of Eisenmenger syndrome; Hypoalbuminemia: Low levels of albumin in the blood; Hyponatremia: Low levels of sodium in the blood. The patient's pregnancy was also a significant factor in her overall clinical picture. At 34-35 weeks gestation, she was not yet in labor, but the potential for labor to begin at any time added another layer of complexity to her management. In preparation for a potential cesarean section, the patient underwent a pre-operative assessment. This assessment included a review of her medical history,

physical examination, and laboratory investigations. The goal of this assessment was to optimize her condition and minimize the risks associated with surgery and anesthesia (Table 1).

The management of this patient with Eisenmenger syndrome undergoing a cesarean section required a multi-faceted approach, encompassing pre-operative optimization, careful intra-operative anesthetic management, and vigilant post-operative monitoring. Each phase of care played a crucial role in ensuring the safety and well-being of both mother and fetus. In the pre-operative period, the primary focus was on stabilizing the patient's condition and optimizing her physiological parameters to minimize the risks associated with surgery and anesthesia. Given her history of Eisenmenger syndrome and the potential for hypoxemia, supplemental oxygen therapy was initiated via a non-rebreather mask (NRM) at a rate of 15 liters per minute. This high-flow oxygen delivery system ensured adequate oxygenation and helped to alleviate her shortness of breath. Continuous monitoring of vital signs, including blood pressure, heart rate, respiratory rate, and oxygen saturation, was essential to assess the patient's response to therapy and detect any signs of deterioration. Regular arterial blood gas analysis was also performed to monitor her acid-base balance and oxygenation status. The choice of anesthesia for cesarean section in a patient with Eisenmenger syndrome is a critical decision, requiring careful consideration of the risks and benefits of each technique. General anesthesia, while sometimes necessary, carries the risk of hemodynamic instability and respiratory compromise, particularly in patients with underlying cardiac conditions. Regional anesthesia, such as epidural or spinal anesthesia, offers a potentially safer alternative, but careful monitoring for hypotension and other complications is essential. In this case, after careful deliberation and discussion with the patient, the decision was made to proceed with epidural anesthesia. This technique involves the injection of a local anesthetic into the epidural space, which surrounds the spinal cord. This results in a loss of

sensation in the lower part of the body, allowing for painless surgery while maintaining the patient's consciousness. Epidural anesthesia has several advantages over general anesthesia in patients with Eisenmenger syndrome. It avoids the potential for airway manipulation and respiratory depression associated with general anesthesia, and it allows for better control of pain and anxiety. Additionally, epidural anesthesia can provide post-operative analgesia, reducing the need for systemic opioids, which can have respiratory depressant effects. The epidural anesthesia was administered using 10 mL of 0.5% bupivacaine, a local anesthetic agent. The patient's vital signs, including blood pressure, heart rate, and oxygen saturation, were continuously monitored throughout the procedure to detect any signs of complications, such as hypotension or bradycardia. Following the successful completion of the cesarean section, the patient was transferred to the post-anesthesia care unit (PACU) for close monitoring and recovery. The epidural catheter was left in place to provide post-operative analgesia,

ensuring adequate pain relief and minimizing the need for systemic opioids. Pain assessment was performed regularly using the Numerical Rating Scale (NRS), a subjective measure of pain intensity. The patient was encouraged to report any pain or discomfort, and the epidural bupivacaine infusion was adjusted accordingly to maintain adequate analgesia. Vital signs, including blood pressure, heart rate, respiratory rate, and oxygen saturation, continued to be closely monitored in the post-operative period. Any signs of complications, such as hypotension, respiratory depression, or infection, were promptly addressed. The patient's post-operative recovery was uneventful, and she was discharged home with her newborn baby after a few days of hospitalization. She was advised to continue monitoring her vital signs and report any concerns to her healthcare provider. A follow-up appointment was scheduled to assess her recovery and ensure that her Eisenmenger syndrome remained stable. She was also advised to continue regular follow-up with her cardiologist for ongoing management of her cardiac condition (Table 2).

Table 1. Timeline of the disease, including anamnesis, clinical findings, laboratory and imaging findings, and the diagnosis.

Timeline	Anamnesis	Clinical finding	Imaging	Diagnosis
15 years ago	-	-	Echocardiogram showing ASD	Eisenmenger syndrome secondary to ASD
1 week before admission	Shortness of breath, especially when active	-	-	Worsening of Eisenmenger syndrome with possible heart failure exacerbation
1 day before admission	Tight stomach	-	-	Possible uterine contractions or Braxton Hicks contractions
On admission	Shortness of breath, phlegmy cough, tight stomach	Blood pressure: 127/83 mmHg, heart rate: 97 bpm, respiratory rate: 24-27 breaths/min, oxygen saturation: 95% on 15 L/min oxygen via NRM, no pallor, distended jugular veins, symmetrical chest, vesicular breath sounds, no heart murmurs, edema in both lower extremities	ECG: Sinus rhythm with HR 125 bpm, right axis deviation, T-wave inversions in leads II, III, aVF, and V1-V6, no signs of LVH	G2P1A0 at 34-35 weeks gestation, not yet in labor, NYHA class III heart failure, Eisenmenger syndrome secondary to ASD, pulmonary hypertension, hypoalbuminemia, and hyponatremia
Pre-operative	-	Hemoglobin: 13 g/dL, leukocytes: 6,520/mm <sup>3</sup> , platelets: 271,000/mm <sup>3</sup> , hematocrit: 42%, PT: 15 s, INR: 1.06, APTT: 34 s, blood glucose: 162 mg/dL, albumin: 2.8 g/dL, AST: 35 U/L, ALT: 26 U/L, urea: 30 mg/dL, creatinine: 0.80 mg/dL, D-dimer: 4.39, Na: 133 mmol/L, K: 3.8 mmol/L, Cl: 98 mmol/L, ABG within normal limits	Chest X-ray: Cardiomegaly	Confirmation of preoperative diagnosis

## Patient Vital Signs During Treatment

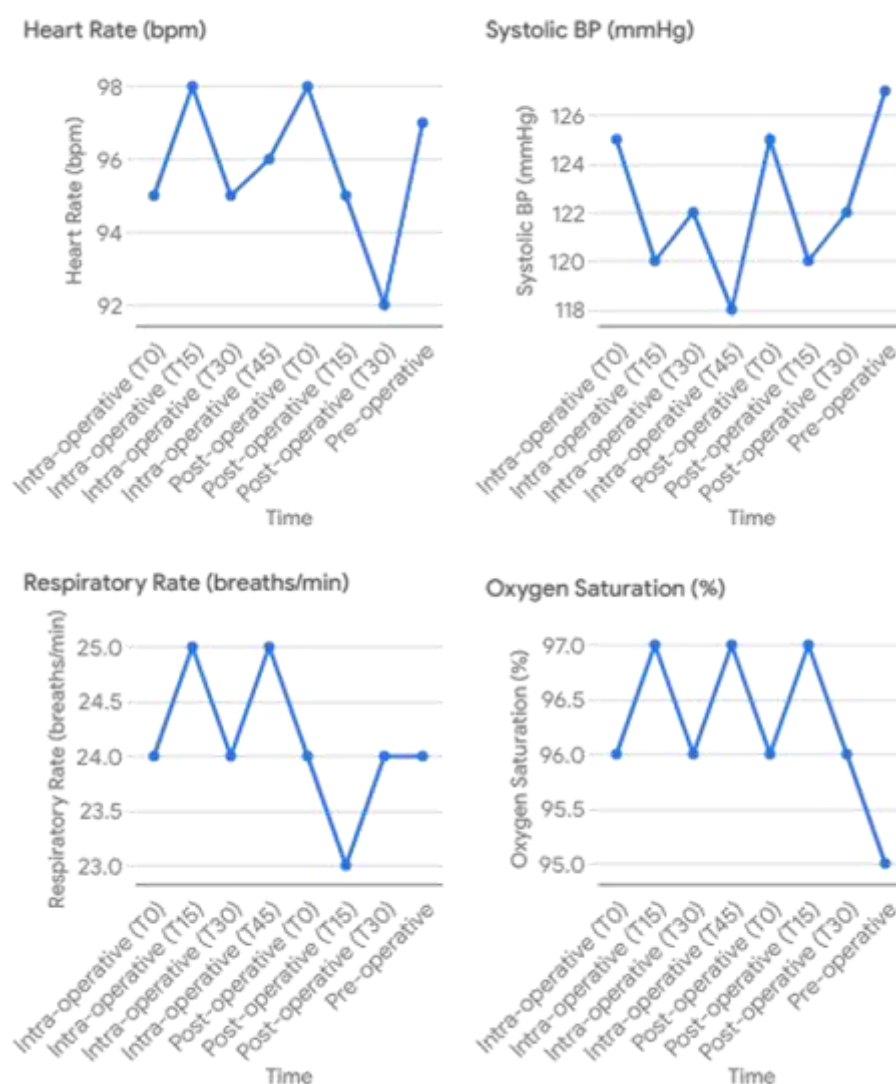

Figure 1. Patient vital signs during treatment.

Table 2. Treatment and follow-up.

Timeline	Treatment	Follow-up
Pre-operative	Supplemental oxygen via NRM at 15 L/min	Monitoring of vital signs, including blood pressure, heart rate, respiratory rate, and oxygen saturation
Intra-operative	Epidural anesthesia with 10 mL of 0.5% bupivacaine	Continuous monitoring of vital signs, including blood pressure, heart rate, and oxygen saturation
Post-operative	Analgesia with epidural bupivacaine	Monitoring of vital signs, pain assessment using the NRS
Discharge	-	-

### 3. Discussion

The case report we've outlined presents a poignant example of the intricate challenges faced when managing a pregnancy complicated by Eisenmenger syndrome. This condition, arising from a congenital heart defect that alters the normal flow of blood through the heart and lungs, presents a unique set of physiological hurdles that are further compounded by the dramatic changes pregnancy brings. Let's delve deeper into the complexities of Eisenmenger syndrome in pregnancy. At its core, Eisenmenger syndrome is a consequence of an unrepaired congenital heart defect that creates a passageway between the left and right sides of the heart. This abnormal connection, often an atrial septal defect (ASD) as seen in our patient, a ventricular septal defect (VSD), or a patent ductus arteriosus (PDA), allows blood to flow from the left side of the heart (where oxygen-rich blood from the lungs enters) to the right side (where oxygen-poor blood is destined for the lungs). This left-to-right shunting, while initially manageable, sets off a chain reaction within the pulmonary circulation. The lungs, accustomed to receiving only the amount of blood needed for oxygenation, are now flooded with excess blood flow. This overload puts a strain on the delicate blood vessels in the lungs, causing them to thicken and constrict over time. This process, known as pulmonary vascular remodeling, leads to increased resistance to blood flow through the lungs, a condition termed pulmonary hypertension. As pulmonary hypertension worsens, the pressure on the right side of the heart rises. Eventually, it surpasses the pressure in the left side of the heart, causing a dramatic reversal of the shunt. Now, instead of blood flowing from left to right, it flows from right to left, bypassing the lungs altogether. This right-to-left shunting allows deoxygenated blood to mix with oxygenated blood, leading to a drop in the overall oxygen content of the blood pumped out to the body. This manifests clinically as cyanosis, a bluish tinge to the skin and mucous membranes, and is a defining feature of Eisenmenger syndrome. Pregnancy, a time of profound physiological changes, presents unique

challenges for women with Eisenmenger syndrome. The volume of blood circulating in the body increases significantly to nourish the fetus and placenta. The heart pumps more blood per minute to meet the increased demands of pregnancy. A cascade of hormonal changes occurs to support fetal development and prepare the body for childbirth. While these adaptations are normal and necessary for a healthy pregnancy, they can be particularly taxing on a woman with Eisenmenger syndrome. The increased blood volume and cardiac output place an additional burden on the right side of the heart, which is already struggling to pump blood against the high resistance in the pulmonary circulation. This can lead to worsening right heart failure, a condition where the right side of the heart is unable to pump blood effectively, leading to fluid buildup in the body. Furthermore, the hormonal changes of pregnancy can affect the pulmonary vasculature, potentially exacerbating pulmonary hypertension. The risk of blood clots also increases during pregnancy, which is particularly concerning for women with Eisenmenger syndrome who are already at a higher risk of thromboembolic events. In our patient's case, her Eisenmenger syndrome was further complicated by hypoalbuminemia and hyponatremia. Hypoalbuminemia, a deficiency of albumin in the blood, can contribute to fluid imbalances and edema, further complicating the management of heart failure. Hyponatremia, low sodium levels in the blood, can also lead to fluid shifts and electrolyte imbalances, potentially affecting cardiac function. The patient's presentation with shortness of breath, phlegmy cough, and edema in the lower extremities suggested that she was experiencing symptoms of heart failure. Her elevated heart rate and respiratory rate were also indicative of her body's attempts to compensate for the compromised cardiovascular function. The need for supplemental oxygen to maintain adequate oxygen saturation highlighted the severity of her condition. Managing a pregnancy with Eisenmenger syndrome requires a delicate balancing act. The goal is to optimize the mother's health while ensuring the safe

delivery of a healthy baby. This often involves a multidisciplinary approach, with close collaboration between cardiologists, obstetricians, and anesthesiologists. The risks associated with pregnancy in women with Eisenmenger syndrome are significant. Maternal mortality rates are high, and there is an increased risk of complications such as heart failure, arrhythmias, thromboembolism, and pre-eclampsia. The fetus is also at risk, with increased rates of prematurity, low birth weight, and stillbirth.<sup>11,12</sup>

Anesthetic management of patients with Eisenmenger syndrome undergoing cesarean section is a critical aspect of care, requiring careful consideration of the unique challenges posed by this complex condition. The choice of anesthesia must be individualized, taking into account the patient's hemodynamic status, the urgency of the procedure, and the potential risks and benefits of each technique. Eisenmenger syndrome is characterized by pulmonary hypertension and reversal of blood flow through a congenital heart defect, leading to cyanosis. This underlying condition creates a delicate balance in the cardiovascular system, making patients susceptible to hemodynamic instability. The physiological changes associated with pregnancy, such as increased blood volume and cardiac output, can further exacerbate this instability. In addition to hemodynamic instability, patients with Eisenmenger syndrome are also at risk of respiratory compromise. The reversal of blood flow through the heart allows deoxygenated blood to bypass the lungs and enter the systemic circulation, leading to hypoxemia. This chronic hypoxemia can be further aggravated by the increased oxygen demands of pregnancy and labor. General anesthesia, while sometimes necessary, carries the risk of further exacerbating hemodynamic instability and respiratory compromise in patients with Eisenmenger syndrome. The induction of general anesthesia can cause significant changes in blood pressure, heart rate, and systemic vascular resistance, potentially leading to decompensation in these patients. Additionally, the use of anesthetic

agents can depress respiratory function, further compromising oxygenation. Regional anesthesia, such as epidural or spinal anesthesia, offers a potentially safer alternative to general anesthesia in patients with Eisenmenger syndrome. By providing analgesia to the lower part of the body, regional anesthesia avoids the need for airway manipulation and the use of systemic anesthetic agents, reducing the risk of hemodynamic and respiratory complications. However, regional anesthesia is not without its challenges. One of the most common complications is hypotension, which can occur due to sympathetic blockade. Hypotension can be particularly dangerous in patients with Eisenmenger syndrome, as it can lead to decreased systemic vascular resistance and increased right-to-left shunting, resulting in further hypoxemia. Other potential complications of regional anesthesia include hematoma formation, infection, and nerve damage. These complications are rare but can have significant consequences. Regardless of the chosen anesthetic technique, meticulous monitoring and management are essential in patients with Eisenmenger syndrome undergoing cesarean section. Continuous monitoring of vital signs, including blood pressure, heart rate, respiratory rate, and oxygen saturation, is crucial to detect any signs of complications. In the case of regional anesthesia, careful titration of local anesthetic agents and the use of vasopressors as needed can help to minimize the risk of hypotension. For patients undergoing general anesthesia, close attention to airway management, ventilation, and hemodynamic support is critical. The successful anesthetic management of patients with Eisenmenger syndrome undergoing cesarean section requires a multidisciplinary approach, involving obstetricians, anesthesiologists, and cardiologists. This collaborative approach ensures comprehensive care and addresses the unique challenges posed by this complex condition.<sup>13,14</sup>

Selecting the optimal anesthesia for a patient with Eisenmenger syndrome undergoing a cesarean section is a multifaceted endeavor, akin to navigating a complex maze with high stakes. It necessitates a



thorough and individualized assessment, considering the patient's unique physiological landscape, the potential risks and benefits of each anesthetic technique, and the delicate balance between maternal and fetal well-being. Let's delve into the intricacies of this decision-making process. Eisenmenger syndrome, a condition characterized by pulmonary hypertension and reversal of blood flow through a congenital heart defect, presents a unique set of challenges for anesthesiologists. The delicate equilibrium of the cardiovascular system in these patients is easily disrupted, making them particularly vulnerable to hemodynamic instability. Pregnancy further complicates the picture, with its inherent physiological changes, such as increased blood volume and cardiac output, placing an additional burden on the already compromised cardiovascular system. General anesthesia, the traditional approach for many surgical procedures, poses significant risks for patients with Eisenmenger syndrome. The process of inducing general anesthesia involves administering medications that render the patient unconscious and temporarily paralyze their muscles, necessitating the insertion of a breathing tube to maintain airway patency and control ventilation. However, this process can trigger a cascade of physiological changes that can be detrimental to patients with Eisenmenger syndrome. The induction of anesthesia can cause fluctuations in blood pressure, heart rate, and systemic vascular resistance, potentially leading to hemodynamic instability and even cardiovascular collapse. Additionally, the anesthetic agents themselves can depress respiratory function, further compromising oxygenation in patients who are already prone to hypoxemia. Moreover, the manipulation of the airway during intubation can trigger reflexes that increase pulmonary vascular resistance, further exacerbating pulmonary hypertension. The use of positive pressure ventilation, a mainstay of general anesthesia, can also increase pulmonary vascular resistance and impede venous return to the heart, further compromising cardiac output. In contrast to the potential hazards of general anesthesia, regional

anesthesia, specifically epidural anesthesia, offers a safer haven for patients with Eisenmenger syndrome. This technique involves injecting a local anesthetic into the epidural space, a potential space surrounding the spinal cord, to numb the lower part of the body. Epidural anesthesia circumvents the need for airway manipulation and systemic anesthetic agents, thereby reducing the risk of hemodynamic and respiratory complications. It provides excellent pain control, allowing for a more comfortable surgical experience and minimizing the need for systemic opioids, which can further depress respiratory function. Epidural anesthesia eliminates the need for intubation, a process that can be particularly risky in patients with Eisenmenger syndrome due to their susceptibility to hypoxemia and pulmonary hypertension. By avoiding airway manipulation, epidural anesthesia minimizes the risk of triggering reflexes that can exacerbate these conditions. The absence of systemic anesthetic agents in epidural anesthesia reduces the risk of respiratory depression, a serious complication that can further compromise oxygenation in patients with Eisenmenger syndrome. Epidural anesthesia provides excellent pain control, allowing for a more comfortable surgical experience and reducing the need for systemic opioids, which can have respiratory depressant effects. Additionally, the effective pain control provided by epidural anesthesia can help to reduce anxiety, which can further exacerbate hemodynamic instability in patients with Eisenmenger syndrome. Epidural anesthesia can be continued into the post-operative period, providing ongoing pain relief and reducing the need for systemic opioids. This can be particularly beneficial in patients with Eisenmenger syndrome, who are more susceptible to respiratory complications. While epidural anesthesia offers numerous advantages for patients with Eisenmenger syndrome, the decision to proceed with this technique is not taken lightly. It requires a thorough assessment of the patient's overall health, including their cardiovascular and respiratory status, as well as a careful consideration of their individual preferences and concerns. In this case, the

decision to proceed with epidural anesthesia was made after a comprehensive evaluation of the patient's condition and a detailed discussion of the risks and benefits of each anesthetic option. The patient was actively involved in the decision-making process, ensuring that her preferences and values were respected. The successful implementation of epidural anesthesia in our patient with Eisenmenger syndrome was a testament to the meticulous technique and unwavering vigilance of the anesthesia team. This intricate procedure, involving the precise delivery of a local anesthetic to the epidural space surrounding the spinal cord, requires a deep understanding of anatomy, pharmacology, and physiology, coupled with a keen awareness of the potential complications. Let's delve into the technical nuances and meticulous management that ensured the success of this epidural anesthesia. Before embarking on the epidural anesthesia procedure, a series of crucial steps were undertaken to ensure the patient's safety and optimize the chances of success. A comprehensive assessment of the patient's medical history, including her cardiovascular and respiratory status, was conducted to identify any potential risk factors or contraindications to epidural anesthesia. The patient was thoroughly informed about the procedure, including its risks and benefits, and provided her consent. A reliable intravenous line was established to administer fluids and medications as needed. The patient was connected to standard monitors, including an electrocardiogram (ECG), non-invasive blood pressure cuff, and pulse oximeter, to continuously assess her vital signs throughout the procedure. The patient was positioned either sitting or lying on her side, with her back curved to widen the spaces between the vertebrae, facilitating access to the epidural space. The epidural space, a potential space between the ligamentum flavum and the dura mater surrounding the spinal cord, is accessed using a specialized needle called an epidural needle. This needle, typically 17-18 gauge and 8-10 cm in length, is carefully inserted into the intervertebral space, guided by anatomical landmarks and a technique

known as the "loss of resistance" technique. The loss of resistance technique involves advancing the needle through the skin, subcutaneous tissue, and ligaments until it encounters the ligamentum flavum, a tough, fibrous band that lies just anterior to the epidural space. A syringe filled with air or saline is attached to the needle, and as the needle is advanced, the anesthesiologist feels a distinct "loss of resistance" as the needle tip enters the epidural space. Once the epidural space is accessed, a test dose of local anesthetic is administered to confirm proper needle placement and rule out inadvertent intravascular or intrathecal injection. If the test dose is negative, meaning no signs of systemic toxicity or spinal anesthesia are observed, the full dose of local anesthetic is injected. In this case, 10 mL of 0.5% bupivacaine was chosen as the local anesthetic. Bupivacaine is an amide-type local anesthetic known for its efficacy, safety profile, and relatively long duration of action. The 0.5% concentration was selected to provide adequate analgesia for the cesarean section while minimizing the risk of motor blockade, which can impair the patient's ability to ambulate and increase the risk of falls. After the initial dose of local anesthetic is administered, a thin, flexible catheter is often threaded through the epidural needle into the epidural space. This catheter allows for continuous infusion of local anesthetic or intermittent bolus doses, providing ongoing pain relief throughout the surgical procedure and into the post-operative period. In this case, the epidural catheter was left in place to facilitate post-operative pain management, reducing the need for systemic opioids and minimizing the risk of respiratory complications. Throughout the epidural anesthesia procedure and the subsequent surgical procedure, the anesthesia team maintained unwavering vigilance, continuously monitoring the patient's vital signs to detect any signs of complications. Hypotension, a common side effect of epidural anesthesia, can be particularly dangerous in patients with Eisenmenger syndrome, as it can lead to decreased systemic vascular resistance and increased right-to-left shunting, further compromising

oxygenation. The anesthesia team was prepared to promptly address any signs of hypotension with intravenous fluids and vasopressors, medications that increase blood pressure. In this case, the patient's blood pressure remained stable throughout the procedure, indicating that the epidural anesthesia was well-tolerated. The continuous monitoring of vital signs allowed for early detection and prompt management of any potential complications, ensuring the patient's safety and well-being.<sup>15-17</sup>

The successful management of our patient with Eisenmenger syndrome undergoing a cesarean section was not a solo performance, but rather a carefully orchestrated symphony of expertise and vigilance. This complex case required the harmonious collaboration of a multidisciplinary team, each member playing a crucial role in ensuring the safety and well-being of both mother and infant. Let's delve into the intricacies of this multidisciplinary approach and the unwavering vigilance that underpinned its success. Managing a pregnancy complicated by Eisenmenger syndrome demands a holistic approach that addresses the intricate interplay between the cardiovascular, respiratory, and obstetric systems. This necessitates the expertise of a multidisciplinary team, each member bringing their unique knowledge and skills to the table. The obstetricians, experts in pregnancy and childbirth, played a pivotal role in monitoring the progression of the pregnancy, assessing fetal well-being, and determining the optimal timing and mode of delivery. Their expertise in managing high-risk pregnancies was crucial in navigating the challenges posed by Eisenmenger syndrome. The cardiologists, specialists in heart disease, provided invaluable insights into the patient's underlying cardiac condition. They meticulously assessed her cardiovascular function, optimized her medical therapy, and provided guidance on managing potential cardiac complications during the perioperative period. The anesthesiologists, experts in pain management and critical care, were responsible for selecting and implementing the safest and most effective anesthetic plan. They carefully considered the

patient's unique physiological challenges and tailored the anesthesia to minimize the risks of hemodynamic instability and respiratory compromise. The nurses, the backbone of the healthcare team, provided continuous care and support throughout the patient's journey. They meticulously monitored her vital signs, administered medications, and provided emotional support, ensuring her comfort and well-being. This collaborative approach ensured that the patient received comprehensive care that addressed all aspects of her complex condition. The seamless communication and coordination among the team members fostered a shared understanding of the patient's needs and goals, facilitating informed decision-making and optimal outcomes. In the delicate landscape of Eisenmenger syndrome, vigilance is not just a virtue, but a necessity. The patient's physiological parameters can fluctuate rapidly, requiring continuous monitoring to detect any signs of deterioration and enable prompt intervention. In the pre-operative period, vigilant monitoring focused on assessing the patient's baseline cardiovascular and respiratory function. This included continuous monitoring of vital signs, such as blood pressure, heart rate, respiratory rate, and oxygen saturation, as well as regular arterial blood gas analysis to assess oxygenation and acid-base balance. During the cesarean section, the anesthesia team maintained unwavering vigilance, continuously monitoring the patient's vital signs to detect any signs of complications. This included close attention to blood pressure, heart rate, and oxygen saturation, as well as monitoring for signs of respiratory depression or excessive bleeding. In the post-operative period, vigilance continued to be paramount. The patient's vital signs were closely monitored for any signs of complications, such as hypotension, respiratory depression, or infection. Pain assessment was also an integral part of post-operative monitoring, ensuring that the patient's pain was adequately controlled and minimizing the need for systemic opioids. This continuous monitoring throughout the perioperative period allowed for early detection and prompt

management of any complications, contributing significantly to the successful outcome of this case. The synergy between the multidisciplinary approach and vigilant monitoring was evident throughout the patient's journey. The collaborative expertise of the team ensured that all aspects of her complex condition were addressed, while the continuous monitoring provided early warning signs of any potential complications, enabling prompt intervention and preventing adverse outcomes. Maintaining adequate blood pressure is crucial in patients with Eisenmenger syndrome. Hypotension can lead to decreased systemic vascular resistance and increased right-to-left shunting, further compromising oxygenation. Conversely, hypertension can strain the right ventricle and exacerbate pulmonary hypertension. Monitoring heart rate provides insights into the patient's cardiovascular response to stress and interventions. Tachycardia, an elevated heart rate, can indicate anxiety, pain, or hypoxemia, while bradycardia, a slow heart rate, can be a sign of certain medications or complications. Monitoring respiratory rate helps to assess the patient's respiratory function and detect any signs of respiratory distress or depression. Tachypnea, an elevated respiratory rate, can indicate anxiety, pain, or hypoxemia, while bradypnea, a slow respiratory rate, can be a sign of certain medications or complications. Oxygen saturation, a measure of the percentage of hemoglobin saturated with oxygen, is a critical parameter in patients with Eisenmenger syndrome. Hypoxemia, a low oxygen saturation, can lead to organ dysfunction and even death. Continuous monitoring of oxygen saturation allows for prompt detection and treatment of hypoxemia.<sup>18-20</sup>

#### 4. Conclusion

This case report underscores the successful management of a cesarean section in a patient with Eisenmenger syndrome, a complex condition that poses significant anesthetic challenges. By opting for epidural anesthesia, the team avoided the hemodynamic instability and respiratory compromise often associated with general anesthesia in such

patients. Meticulous planning, execution, and monitoring were crucial to this positive outcome. The patient's stable hemodynamic parameters throughout the procedure and post-operative period emphasize the safety and efficacy of epidural anesthesia in this context. This case reinforces the importance of a multidisciplinary approach, with close collaboration between obstetricians, anesthesiologists, and cardiologists, to ensure comprehensive care for pregnant women with Eisenmenger syndrome. It serves as a valuable example for clinicians managing similar cases, demonstrating that safe childbirth is achievable with careful consideration and execution.

#### 5. References

1. Sharma A, Parasa SK, Gudivada KK, Gopinath R. Differential cyanosis and undiagnosed Eisenmenger's syndrome: The importance of pulse oximetry. *Anesth Essays Res.* 2014; 8(2): 233–5.
2. Bennett JM, Ehrenfeld JM, Markham L, Eagle SS. Anesthetic management and outcomes for patients with pulmonary hypertension and intracardiac shunts and Eisenmenger syndrome: a review of institutional experience. *J Clin Anesth.* 2014; 26(4): 286–93.
3. Chi SI, Kim HJ, Seo K-S. Deep sedation for dental treatment in a Down syndrome patient with Eisenmenger syndrome: a case report. *J Dent Anesth Pain Med.* 2016; 16(1): 67–71.
4. Kumar A, Kumar N, Sneha K, Agarwal M, Kumar S. Eisenmenger syndrome and emergency laparotomy: a case report. *Egypt J Cardiothorac Anesth.* 2019; 13(2): 35.
5. Lakshmi K, Nk S, Bk V, Rajan. Subarachnoid block in transurethral surgery for bladder tumor in Eisenmenger's syndrome. *Res Opin Anesth Intensive Care.* 2020; 7(2): 244.
6. Lopez BM, Malhamé I, Davies LK, Gonzalez Velez JM, Marelli A, Rabai F. Eisenmenger syndrome in pregnancy: a management

- conundrum. *J Cardiothorac Vasc Anesth*. 2020; 34(10): 2813–22.
7. Toyama H, Takei Y, Saito K, Takahashi K, Suzuki T, Oishi H, et al. Venovenous extracorporeal membrane oxygenation during bilateral lung transplantation for a patient with Eisenmenger syndrome complicated with giant pulmonary artery aneurysm, azygos continuation, and central airway obstruction. *J Cardiothorac Vasc Anesth*. 2022; 36(8 Pt B): 3132–8.
  8. Jha N, Divya MB, Jha AK. Management and outcomes of pulmonary artery hypertension and Eisenmenger syndrome during pregnancy: a prospective observational cohort study. *Obstet Anesth Dig*. 2024; 44(2): 98–98.
  9. Hwang BM, Sim JY, Cho SK, Lee DM. Epidural anesthesia for cesarean section in a parturient with Eisenmenger's syndrome. *Daehan Macwi'gwa Haghoeji*. 2000; 38(3): 563.
  10. Ghai B, Mohan V, Khetarpal M, Malhotra N. Epidural anesthesia for cesarean section in a patient with Eisenmenger's syndrome. *Int J Obstet Anesth*. 2002; 11(1): 44–7.
  11. Sakuraba S, Kiyama S, Ochiai R, Yamamoto S, Yamada T, Hashiguchi S, et al. Continuous spinal anesthesia and postoperative analgesia for elective cesarean section in a parturient with Eisenmenger's syndrome. *J Anesth*. 2004; 18(4): 300–3.
  12. Pandey R, Garg R, Nath MP, Rajan S, Punj J, Darlong V, et al. Eisenmenger's syndrome in pregnancy: use of proseal laryngeal mask airway (PLMA) and epidural analgesia for elective cesarean section. *Acta Anaesthesiol Taiwan*. 2009; 47(4): 204–7.
  13. Parneix M, Fanou L, Morau E, Colson P. Low-dose combined spinal-epidural anesthesia for cesarean section in a patient with Eisenmenger syndrome. *Obstet Anesth Dig*. 2009; 29(3): 165–6.
  14. Duman A, Sarkilar G, Dayioglu M, Ozden M, Görmüs N. Use of remifentanyl in a patient with Eisenmenger syndrome requiring urgent cesarean section. *Middle East J Anesthesiol*. 2010; 20(4): 577–80.
  15. Minicucci S, Segala V, Verdecchia C, Sismondi P, Casabona R, Sansone F. Safe management of cesarean section in a patient of Eisenmenger syndrome. *Ann Card Anaesth*. 2012; 15(4): 296–8.
  16. Sim H, Lee MJ, Lee J-H, Kim E. Successful management in a pregnant woman with Eisenmenger's syndrome undergoing emergency cesarean section under general anesthesia. *Korean J Anesthesiol*. 2014; 67(Suppl): S69-71.
  17. Mishra L, Pani N, Samantaray R, Nayak K. Eisenmenger's syndrome in pregnancy: Use of epidural anesthesia and analgesia for elective cesarean section. *J Anaesthesiol Clin Pharmacol*. 2014; 30(3): 425–6.
  18. Kim GS, Yang M, Chang CH, Lee EK, Choi JY. Management of cardiac arrest in a parturient with Eisenmenger's syndrome and complete atrioventricular block during Cesarean section: a case report. *Korean J Anesthesiol*. 2015; 68(6): 617–21.
  19. Gehlot RK, Verma D, Raiger LK. A challenging case of a successful outcome of cesarean section with combined spinal-epidural technique in a parturient with Eisenmenger syndrome. *Ain-Shams J Anaesthesiol*. 2021; 13(1).
  20. Aspi MTB, Ocsan PMF. The use of point-of-care assessments and advanced hemodynamic monitoring in a patient with Eisenmenger syndrome for cesarean section: a case report. *Int J Surg Case Rep*. 2021; 89(106601): 106601.